

## RISKWSE

ISSUE 56 | JUNE 2019 SOUTH AFRICA

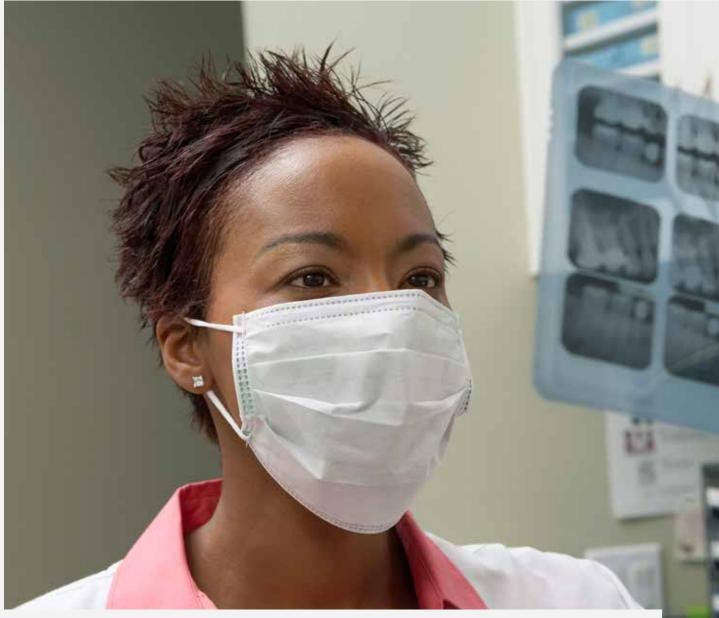

### The root of the problem or vice versa... Endodontic treatment is an area of dentistry that enjoys more than

Endodontic treatment is an area of dentistry that enjoys more than its fair share of dentolegal risk



### **Editorial**

### DR ALASDAIR MCKELVIE





**ELCOME TO THE LATEST EDITION** OF RISKWISE. I HOPE YOU ENJOY **READING THROUGH THE VARIOUS** ARTICLES AND CASE REPORTS WHICH WE PROVIDE TO HELP YOU MANAGE YOUR RISK AND RESOLVE SOME OF THE MORE COMMON ISSUES THAT CAN ARISE IN THE PROVISION OF CARE TO YOUR PATIENTS.

I have just completed a two week trip to South Africa where we held five roadshow events collaboratively with KC Makubele, CEO of SADA and Dr Kwinda, currently HPCSA Ombudsman. We also had presentations from Dr Kobus Barnard, SADA dental mediator. We hope those who attended enjoyed each event.

### **INDEMNITY**

If you believe the myths that we are overcharging members in South Africa for indemnity and settling cases we should be defending for commercial expediency, then I hope I was able to convince all those who heard me speak that these myths are not based on facts or data. Our data over the last ten years suggests we are setting our subscriptions responsibly. We know that occurrence-based indemnity is still the preferred choice for many dentists and oral health professionals and that they understand that whilst claimsmade insurance can be attractively priced lower than occurrencebased indemnity at the start, the reality is that somewhere along the way you still have to pay for the risk in the dental environment. Our data also confirms that the majority of claims against dentists arise a number of years after the treatment was provided, and in many cases the error or negligence may not be particularly obvious to the dentist, yet needs to be reported to a claims-made insurer when it happens. There is no obligation to report clinical incidents to an occurrence-based indemnifier and there is no need to purchase run off cover. All your future risk is included in your membership of Dental Protection which you stop paying the day you stop working.

### ARE OUR PATIENTS ALL CONSUMERS?

Aside from the cost of indemnity, we continue to receive requests for assistance from dentists in South Africa who get caught out by the consumer-based approach of their patients. Patients are buying dentistry on price and not on clinical need. I have seen a number of examples where patients are shopping around with a treatment plan until they receive a quote that meets their budget.

The treatment they require may not be clinically appropriate, but they are making financially driven demands on dentists to provide care on their terms rather than on their needs. I heard of one case where the patient was unwilling to pay for a consultation because it had already been provided by the first dentist in the shoparound chain. This cannot be the correct way to deliver proper and sustainable quality healthcare. The Constitution recognises patient autonomy, yet the Constitution would not recognise the behaviour of these patients it was set up to protect.

I also received a request for assistance from a member who had provided an excellent standard of care for a patient with pulpitis. At the first visit, the patient paid for a pulp extirpation in a lower molar tooth. A very accurate cost estimate was then emailed out to the patient, who then returned for a second appointment where the endodontic procedure was completed. The costs for this treatment remained outstanding and in an email the patient said that she would not have agreed to the procedure had she been aware at the outset how much it was going to cost. This suggests cost mattered more than quality. Her email implied she had not received the cost estimate, which was clearly dispatched by the dental practice. What was not clear was whether there had been a conversation about the estimated costs of the entire procedure at the first visit. It is the quality of the discussion that matters most in the consent process and, with a legal and ethical obligation to discuss costs before a patient agrees to proceed with treatment, a failure to do so, even if a written estimate is subsequently provided, leaves you open to exploitation by a scurrilous consumer masquerading as a patient.

### **COMMUNICATION IS KEY**

As you work your way through the various articles in this edition of Riskwise, you should see that good communication remains a priority in any professional relationship with a patient. Getting the treatment right is the easy part. Communicating effectively with the person attached to the teeth and mouth more often than not determines the outcome when disputes arise.

Best wishes,

Dr Alasdair McKelvie BDS LLM Head of Dental Services Southern Africa

alasdair.mckelvie@dentalprotection.org

### Contents

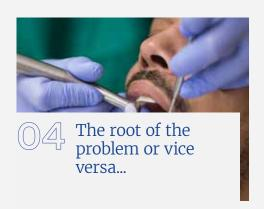

Endodontic treatment is an area of dentistry that enjoys more than its fair share of dentolegal risk.

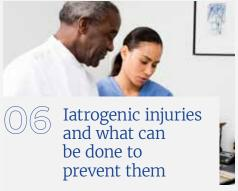

Wherever you are in the world, there is generally a legal obligation in place that sets out the duties of employers to ensure appropriate standards of quality and safety in a dental practice.

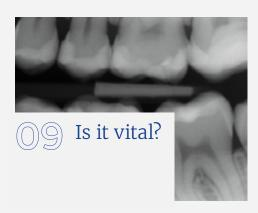

Carrying out a thorough assessment of a patient's oral health.

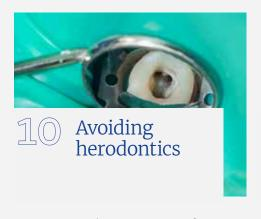

Managing unrealistic expectations from the outset.

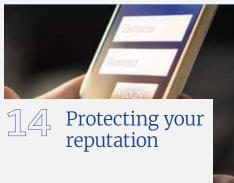

Monitoring comments on social media platforms.

### **Editor** Anna Francis

**Design**Conor Walsh

Print
Colour Magic

**Production**Emma Senior

### Contributors

Simrit Ryatt Louise Eggleton





### The root of the problem or vice versa...

Endodontic treatment is an area of dentistry that enjoys more than its fair share of dentolegal risk. **Dr Martin Foster**, dentolegal consultant, looks how this risk can be managed and reduced

n the league table of treatments giving rise to complaints and claims, endodontics is near the top of the leader board. There are various reasons for this.

First of all, endodontic treatment is inherently tricky. Even a straightforward case can have a variety of built-in risks and pitfalls to get in the way of an ideal outcome.

Another important factor is the operator. Historically, endodontic related cases tended to be associated with more recently qualified dentists. This could lead to an assumption that contributing factors – such as limited experience and over-enthusiasm – were resulting in treatment being embarked upon that had a poor prospect of a successful outcome from the start. However, more recently, there has been a trend that suggests the majority of cases actually involve more experienced dentists, so it is clearly not quite such a simple picture.

As well as frequency of complaints and claims, endodontic cases can potentially be costly to deal with. In many instances the argument is put forward that the dentist was responsible for causing the need for treatment in the first place. From the patient's perspective, the tooth was not painful until the filling was placed. Then, after having RCT, the patient learned that further treatment was necessary (eg a crown, retreatment or even extraction and implant placement) all of which incurred an unexpected and unwelcome cost for the patient.

So how should dentolegal risk be reduced when dealing with endodontic treatment?

### **PRE-TREATMENT**

Some dentolegal risks develop before treatment even starts, so it is important that a thorough assessment of the case is made early on to prevent subsequent surprises for the patient or dentist.

Making a diagnosis and deciding upon root treatment in the absence of appropriate radiographs is asking for trouble. So is embarking upon a heroic quest to "save" a tooth of dubious prognosis, or protecting the patient from a full knowledge of the risks, potential outcomes and costs. Avoiding these common pitfalls makes a lot of sense, as does adopting a structured approach to include appropriate special tests, a definitive diagnosis, restorability assessment and a demonstrable, valid consent process – all of which reflects good practice.

### **DURING TREATMENT**

Some complications can arise despite the best efforts of the clinician. All dentists know that an endodontically-treated tooth is more brittle and liable to fracture. A dentolegal risk associated with this is the possibility

of a coronal fracture between visits, which renders the tooth unrestorable. The patient needs to be forewarned of this potential complication to avoid the dentist being blamed for the loss of the tooth. All too many cases arise from the patient forming the view that he/she would still have the tooth if it had not been for the dentist messing up the treatment — particularly if the tooth was symptomless in the first place.

File fractures and perforations should not happen, but they do. Taking a careful approach will certainly lessen the clinical risk. Dentolegal risk can be reduced by warning the patient of the possibility of complications and their practical implications at the outset. Explaining something only after it happens is often seen as an excuse by a patient unexpectedly facing additional treatment costs.

The best dentolegal defence in cases involving hypochlorite accidents or the ingestion/inhalation of instruments or other objects is making sure these don't happen. If they do, defence is... well actually, there is no defence.

### **POST TREATMENT**

After treatment, dentolegal risks still remain. These may originate from a patient disappointed to be having further problems, or surprised by an outcome that was not anticipated. Another source is from "second dentist" syndrome – when another clinician identifies a "problem" about which the patient was completely unaware. This may be an issue that was not picked up by the treating dentist. It may not actually be a problem at all but simply a matter of interpretation of a result. A good posttreatment radiograph can be a helpful defence against this dentolegal risk.

If there is a "sub-optimal" result, it is good to spot this at the time so that the situation can be clarified with the patient. Any appropriate steps can then be taken to remedy the problem or perhaps simply to keep the case under review. The main thing is that the patient is made aware of the situation. If on the other hand, the patient learns of an issue from a third party at a later date, it can be viewed as a more serious fault – or worse, a cover up.

### **CASE ASSESSMENT**

Assessing any case before starting is the key to managing both clinical and dentolegal risk.

It is important not to take on cases beyond your expertise and to recognise your limitations. Risks can arise from being talked into treatment, wanting to be helpful, feeling sorry for patients, not being able to say no or not being able to admit to having concerns about the case.

Patients may present with a less than ideal root filling on a radiograph, but it is worth pausing before recommending re-treatment. Consider first if you can improve on the clinical outcome. Do you think treatment is necessary? Would the patient actually benefit? The position may be stable and symptomless. Remember, patients measure success as a tooth being retained in a functional condition with no symptoms.

A structured case assessment – taking into account clinical and patient factors – can be a very helpful way to avoid wandering into trouble and questioning what you have undertaken.

One good example of a structured case assessment tool can be found on the website of the American Association of Endodontists.<sup>1</sup>

A structured approach allows the clinician to categorise the difficulty of the case and to advise the patient accordingly. Managing expectations is an important part of reducing dentolegal risk, but you can only manage patients' expectations if you have an idea of what to expect yourself.

### **SOME TIPS**

- Assess the case and manage patient expectation.
- Give a clear explanation of what to expect with regards to outcomes, risks and costs and avoid surprises.
- Be realistic and avoid herodontics know what is possible, when to say no and when to refer.
- Avoid too little rubber dam and too little control of hypochlorite.
- Check files and canals carefully if there is a fracture or a perforation, you must be the first to know... and the patient must be told by you. A less than ideal outcome can be made worse if not noticed/acknowledged or appears to have been covered up.
- Try to avoid "second dentist syndrome"

   know how to judge "success" in the work of others.
- Try to avoid "second dentist syndrome"
   know how to judge "success" in the work of others.



## Iatrogenic injuries and what can be done to avoid them

Wherever you are in the world, there is generally a legal obligation in place that sets out duties of employers to ensure appropriate standards of quality and safety in a dental practice. Simrit Ryatt, dentolegal consultant, looks into some iatrogenic injuries and what can be done to avoid them

his legal obligation can include a delegable duty to team members to make sure equipment used in the treatment is safe and maintained to be in good working condition in accordance with manufacturers' instructions. It is nevertheless important to emphasise that it remains the responsibility of the clinician who is handling a piece of equipment to ensure a patient is not inadvertently harmed, either by operator carelessness or equipment malfunction.

Experience is generally a good thing, as you become more comfortable with dealing with challenging situations throughout your working day. It is also worth bearing in mind that an experienced clinician may subconsciously overlook the risk attached to hazards in a dental surgery, particularly

where the risk has been identified but not corrected for a while.

No matter how careful you are, there are some scenarios that are impossible to predict and are not under your direct control, such as sudden movements by an anxious patient. In light of this, it is important that we manage risk by focussing on the things that we can control, by ensuring that a regular risk assessment of the surgery equipment and operative procedures is carried out.

A good example of how this may be put into practice is to plan procedures in advance and adopt a checklist approach to ensure that the required materials and equipment are readily available and on-hand.

It goes without saying that personal protective equipment at work protects both the members of the dental team and patients. All members of the dental team play a part in identifying hazards and risks and reporting them before they cause injury. Risk assessment and reporting should be discussed at team meetings and follow-up actions should be notified to all team members. It is also important to keep a record of these discussions for future reference.

To help your understanding of how incidents can occur, we have highlighted some examples from our case library. We have also highlighted the learning opportunities each incident provided.

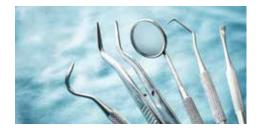

### CASE STUDY - A LACERATION FOLLOWING AN EXTRACTION

Mr D attended the dentist and during his examination he expressed his wish to have implants to restore the existing space he had from the extraction of teeth 45 and 46 around 20 years previously. The dentist also noted that tooth 47 had fractured beyond repair, but other than that, the patient had maintained a good standard of oral health.

### HOW DID THE ACCIDENT HAPPEN?

At a subsequent appointment, the dentist was using a luxator around tooth 47 that slipped and lacerated the adjacent soft tissue. The laceration on the inside of the cheek was severe and extensive.

### **HOW WAS THIS MANAGED?**

The dentist explained what had happened to the patient and offered an immediate apology. The area was sutured and a review appointment was arranged for the following day. The patient was contacted by telephone later in the evening and he explained he was in some discomfort and was aware of some swelling in the area of the wound.

### AT THE REVIEW APPOINTMENT

At the subsequent review appointment the wound was assessed and the swelling noted. It was agreed that the injury was largely avoidable and had been caused by an error in technique, and as such, the risk of this type of injury had not been discussed.

The patient subsequently had to take a week off from work and advised the dentist of his intention to claim for compensation for his pain, suffering and loss of earnings.

The dentist called Dental Protection and our team was able to negotiate an early and appropriate settlement, protecting the member's position and avoiding any risk of escalation.

### **LEARNING POINT**

 Although the dentist was very experienced, the error was attributed to a lapse of concentration which had unfortunate consequences. On reflection, the dentist realised perhaps his access to the area could have been improved and his finger rests more stable and sturdy. His reflection and subsequent analysis was recorded and shared with the rest of the team in the hope that a similar situation may be prevented in the future.

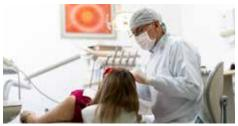

### **CASE STUDY - A CHEMICAL BURN**

Miss C attended her dentist complaining of discomfort from tooth 27 following a dislodged restoration. A radiograph was taken, which showed that the distal-occlusal cavity was in close proximity to the dental pulp and that there was caries present. Miss C was made aware of the radiographic and clinical findings and informed that root canal treatment may be necessary.

As anticipated, during the process of excavating caries, the pulp was exposed and the first stage of endodontic treatment was carried out. During irrigation of the root canal system, the irrigation syringe tip detached from the body of the syringe and a small volume of sodium hypochlorite splashed over the patient's face. Miss C was advised to immediately rinse her face, and the initial stage of the endodontic treatment was completed.

At the subsequent appointment Miss C reported some soreness in the area that had been in contact with the hypochlorite. The dentist completed the endodontic treatment and was satisfied with the postoperative result. The patient complained and requested compensation for the adverse incident and threatened to escalate her concerns to the HPCSA.

After seeking advice from Dental Protection, it was agreed that the treatment fees should be refunded and a contribution was made by Dental Protection towards the cost of treatment provided by a specialist dermatologist.

### **LEARNING POINTS**

- Reflecting upon his treatment, and with the benefit of hindsight, the dentist acknowledged he should have used a rubber dam. The dentist always found accessing the tooth easier without a rubber dam and would generally place it after gaining access. He did not routinely apply a rubber dam at emergency appointments, and the incident reminded him of the need to do so in future.
- Always ensure that the irrigation needle is fully engaged on the body of the syringe and avoid excessive force during the irrigation process.

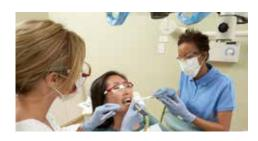

### CASE STUDY - A BURN INJURY TO THE LIP AND CHEEK DURING AN EXTRACTION

During a surgical procedure under sedation, a dentist caused an accidental injury to the lip and cheek of Ms W. The surgical procedure involved making gingival incisions, raising a flap and trimming away bone to remove a partially erupted 48. During the procedure, the right cheek mucosa was burnt by contact with an electro-surgery tip that was being used to trim some soft tissue.

### HOW WAS THE SITUATION MANAGED?

The wound was carefully cleansed and closed with sutures.

The fiancé of the 35-year-old patient joined her in the recovery room, and although they accepted the explanation at the time, they called later that evening to complain.

A month later the wound had healed fairly well, but there was a residual indentation remaining which was quite apparent. Ms W was concerned the indentation would be present in four months' time, when she was due to get married. The dentist and his clinic agreed to arrange treatment for her with a plastic surgeon and they were informed there was a good chance the wound would heal completely with minor surgery.

Ms W went on to claim for compensation. Although the dentist had expressed his regret at what had happened and arranged for further specialist care, there was still an expectation that the exercise of a reasonable standard of care would have meant that such an injury would not have occurred.

### **LEARNING POINT**

 A team meeting was held following the incident and everyone acknowledged how potentially easy it was to cause such an injury, especially when patients have been locally anaesthetised and also sedated. In recognising the risk, the team were in a position to avoid future occurrences.

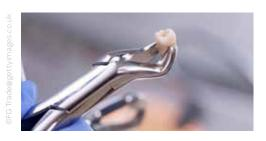

### **CASE STUDY - CRUSH INJURY**

Mr K was booked in for a routine extraction of tooth 27, which had been causing discomfort and was unrestorable. A mesial-occlusal restoration was planned for 36 at the same appointment.

The dentist completed a composite filling in 36 and then set about extracting the 27. The procedure took longer than expected, but eventually the tooth was extracted in one piece.

Following the extraction, the dentist noticed Mr K had developed some bruising around the lower lip which had been caused by the forceps or elevator trapping the soft tissue. The dentist had not noticed this at the time, presumably because of his focus on the challenge of the extraction itself, and being under some stress knowing that a number of other patients were waiting to see him and that he was now running very late.

### HOW WAS THE SITUATION MANAGED?

The dentist immediately apologised and also contacted Mr K later on that day. As Mr K was grateful to have had the problematic tooth extracted, he did not take the matter further and accepted the apology.

### **LEARNING POINTS**

- The dentist acknowledged that he had been so focussed on the challenging 27 extraction that he had forgotten the lower lip was also anaesthetised. As they were understaffed, he had been sharing a nurse with another clinician and usually his nurse would be on-hand to notice an event such as this. At the next practice meeting this incident was discussed and it was agreed the dentist should always be supported by a dental nurse when carrying out extractions and also to be mindful of the risk of soft tissue injuries to anaesthetised areas.
- Complications always seem to occur
  when there is time pressure. There
  should be protocols in place for
  managing such situations. In this case,
  a collective team decision was made that
  should a dentist run particularly late,
  patients would be advised of the delay
  and given the option to rearrange their
  appointments or be seen by another
  dentist if possible.



### CASE STUDY - MECHANICAL INJURIES

A newly qualified dentist mentioned to her principal that the fixation plate that attached the x-ray machine to the wall was not stable and when the arm was fully extended, the pressure on the plate caused some movement. The machine was wall-mounted to the left of the patient chair and had to be extended fully when taking radiographs on the right hand side. The arm was not stable at its full extension and would often drop after it had been aligned to expose the film. As a result, the final images were of limited diagnostic value as they did not capture the teeth and surrounding areas.

The young dentist asked for the fixation mechanism to be repaired or replaced. The principal resisted this and believed the dentist was over-reacting. He suggested an 'alternative technique' that he thought would remedy the problem. His solution was to forcibly wedge the collimator so it would sit next to the patient and the x-ray arm would not slip down.

The dentist called Dental Protection and a dentolegal consultant suggested the member put her concerns in writing to the principal. It was suggested her concerns could be justified by carrying out a risk assessment of the situation to identify what issues could arise and what harm could flow from a potential incident. It was also pointed out that should the dentist believe the working environment was hazardous, as she was controlling the handling of the equipment, it would be her responsibility to ensure it was safe.

Before the dentist could consider the advice further, she realised her next patient was due and required a radiograph. Unfortunately, the x-ray machine fell off the wall and took the surgery chair-light down with it, striking the patient on the head.

### HOW WAS THE SITUATION MANAGED?

The patient was able to have the x-ray in the next room and the principal immediately set about arranging for the x-ray machine and surgery chair-light to be repaired.

### **LEARNING POINT**

 The principal recognised he should have immediately addressed the situation.
 The patient was not injured but was unsettled, and the practice called later on that day to ensure they were alright.



### **SUMMARY**

These case studies highlight the importance of team work, learning from mistakes and how risk awareness can reduce the number of injuries that are often avoidable.

Where risks can be avoided, such as the placement of a well-fitting rubber dam for all endodontic procedures, it is surprising why anyone would risk not doing so. Similarly, when equipment is well maintained this reduces the risk to staff and patients.

These examples demonstrate the value of a sincere and sympathetic apology and the importance of professional support. Although some patient safety incidents may require additional help in order to resolve the situation to the patient's satisfaction, a telephone call following an incident can go a long way to convey care and indicate genuine concern, and can help reduce the chance of a patient taking matters further.

Whether it is in the form of professional advice, help with writing a response to a patient or assistance with arranging formal compensation, Dental Protection is here to protect the careers and reputations of members.

## Case Study Is it vital?

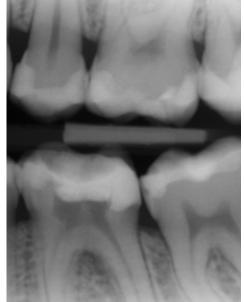

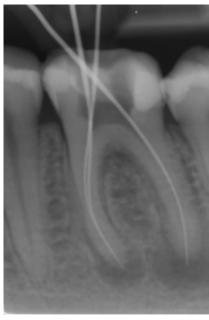

r R attended a practice as a new patient. He reported no symptoms although during the examination the dentist noted the large composite restoration at 36, which had a small fracture to one side. The dentist promptly repaired the fracture with composite and placed a note on the clinical records to monitor the tooth

Mr R returned six weeks later complaining of pain and swelling on the lower left side of the mandible. The dentist suspected periapical periodontitis at 36 and the diagnosis was confirmed by the periapical radiograph, which clearly showed pathology at the root apices of the 36.

The somewhat unhappy patient was concerned that he would lose the tooth, but was reassured by the dentist that the tooth could be saved by carrying out root canal therapy, although she did also advise that extraction could still be an option.

The dentist extirpated the diseased pulp and a temporary dressing was placed. Mr R's symptoms resolved and he returned at a later date for the completion of the endodontic treatment.

The dentist had previously noted the curvature of the mesio-buccal root and suspected the canals may be sclerosed. She mentioned to the patient that the mesio-buccal root could therefore be difficult to navigate and could compromise the quality of the root canal treatment.

During the canal preparation phase of the treatment, a file fractured in the mesio-buccal canal. A radiograph confirmed that approximately 12mm of the file remained in the root and about 3mm of this was beyond the apex. The dentist was unable to retrieve the fractured file and informed the patient about what had happened.

She explained to the patient that instrument breakage was a recognised complication – particularly in curved roots. Mr R became upset when it was suggested that he would now need to see a specialist to complete the treatment. He left the surgery before the dentist could place a temporary restoration, saying that he no longer trusted her.

She did not hear anything further from Mr R, until she received a treatment plan and cost estimate from a specialist endodontist whom the patient had seen. A few days later, the dentist also received a letter from the HPCSA, notifying her of Mr R's complaint. The dentist immediately contacted Dental Protection for advice.

The discussion of the case with one of our dentolegal consultants was a good opportunity for the dentist to reflect on the incident. She realised that she could have undertaken further investigations prior to repairing the fractured composite – such as a vitality test, and if this was negative, considered a periapical radiograph to check for any periapical pathology. This would have revealed the existing pathology at 36, at which point discussions could have taken place with Mr R, potentially avoiding the symptoms experienced by the patient some weeks later.

The dentist also noted that she had not followed her normal routine of discussing all the risks of endodontic therapy with the patient. She had been eager to commence treatment given the patient's symptoms, and had cut short the conversation about the risk of instrument fracture in a sclerosed canal, meaning that she wasn't possibly as clear as she would have wished, and had also not offered a specialist referral.

The precipitating trigger for the complaint was the broken instrument, but the other predisposing factors also contributed to this outcome. The fractured file in isolation may not have incited such an uncompromising

response from the patient if he had been fully informed, and if the diagnosis had been made at the time of the initial examination appointment.

Dental Protection provided support and advice to the dentist throughout her case, and covered the costs of the remedial treatment with the specialist.

With our advice and guidance, the dentist was able to demonstrate to the HPCSA that she had reflected on the case and had learned from the experience and applied that learning to her daily practice. This included clinical aspects of care, as well as consent and effective communication. As a result, the HPCSA took no action.

- The dentist has a responsibility to carry out a thorough assessment of a patient's oral health at the time of the initial examination and prior to any treatment, including applying any special tests. In this case, vitality tests could have been carried out, which would likely have prevented the unfortunate sequence of events.
- Providing the patient with the necessary information – such as all treatment options available, along with the advantages/disadvantages, risks and consequences – enables the patient to make an informed decision over what approach they wish to take, and contributes to obtaining valid consent.

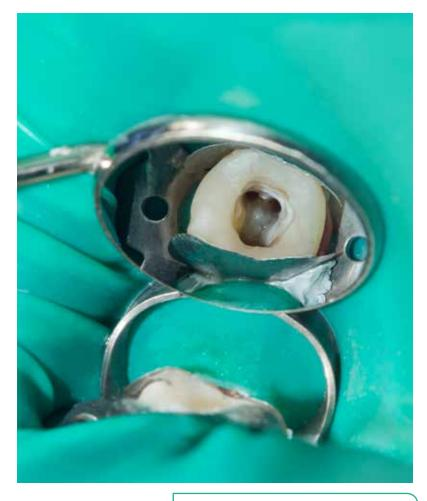

## Avoiding herodontics

s B was suffering from pain that kept her awake at night. An examination by the dentist established tooth 27 was the cause of discomfort. The 27 had extensive decay and a missing buccal wall. Ms B had an otherwise intact arch and was keen to save the tooth – her preference was to avoid an extraction.

The dentist explained that endodontic treatment carried little prospect of success, especially with the extent of damage to the enamel walls, and extraction was offered as the only realistic alternative.

Ms B was quite persistent in her demands for root treatment, along with a full coverage crown, and was unwilling to be referred to a specialist. The dentist felt pressurised by the patient and embarked upon the endodontic treatment against her better judgement.

Five visits later, only two of the canals had been located and the third may have been perforated as it bled on instrumentation. This was discussed with Ms B and the tooth was dressed.

Whilst the endodontic treatment was becoming more complicated, Ms B was still unwilling to consider an extraction and was forceful in her request for the root treatment to be completed by the practitioner.

Further explanations were provided, but despite this Ms B remained convinced that a crown would solve the problem. She decided to visit a second dentist and was informed that the tooth had an incomplete root canal treatment.

The first dentist received a letter of complaint questioning why the endodontic treatment had not been completed in five visits and why she had been charged for this incomplete and unsuccessful treatment.

The dentist contacted Dental Protection for advice on how best to respond.

Whilst the clinical records were detailed, the practitioner was vulnerable in some areas regarding the clinical care provided. In terms of the pre-operative assessment, the restorability status of the tooth at the outset was questionable. During the procedure the dentist could not place a rubber dam because of insufficient residual coronal tissue and owing to a lack of anatomical landmarks, a perforation occurred. With hindsight, the practitioner realised that the decision to carry out an endodontic procedure had been a poor one, and she should not have attempted the procedure in the first place.

With Dental Protection's advice and assistance the complaint was resolved by refunding Ms B for the initial endodontic treatment and also contributing towards the cost of the second dentist's assessment.

- Be alert to patient-led dentistry and the demands of strong-willed patients. Unrealistic expectations should be identified and managed from the outset. The reasons why the treatment is inappropriate should be communicated effectively.
- Avoid being coaxed by persistent patients into carrying out treatments which are doomed to fail.
- Just because a patient appears willing to or provides you with consent to treatment, it does not necessarily justify an intervention with no prospect of success.
- In this particular case, the complaint was resolved by a detailed letter of explanation and a refund of fees.
- In trying to mollify the patient, the dentist had spent over three hours attempting treatment that was essentially doomed to fail, and then had to spend even more time managing the resulting complaint.
- This case highlights the dangers of attempting heroic dentistry; dentists are unlikely to be thanked for lack of success.
- Unrealistic expectations should be managed carefully from the outset.

### A foreseen fracture

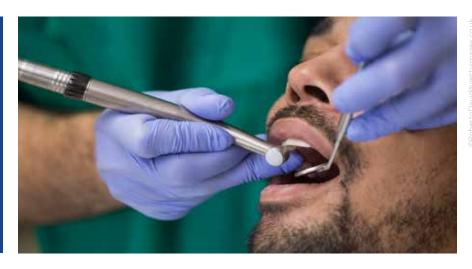

r G attended an emergency appointment complaining of acute pain in his upper left quadrant. The dentist identified a carious cavity at tooth 26.

Having undertaken a thorough examination, including vitality testing and exposure of a periapical radiograph, a diagnosis of irreversible pulpitis was made. The dentist noted the curvature of a disto-buccal root, which appeared from the radiograph to be in very close proximity to the floor of the maxillary sinus.

Mr G was keen to have this tooth extracted and the dentist, mindful of her obligation to offer all treatment options, also discussed root canal therapy and suggested that given its complexity, there was also the option of a referral to a specialist colleague.

Mr G was informed of the potential risks and complications of an extraction, and in particular, the possibility of a fracture of the curved portion of the disto-buccal root. The risk of a potential oral-antral communication and the possibility of the retained root being displaced into the maxillary sinus were also discussed. The usual general risks – such as bleeding, bruising and postoperative infection – were also explained, with the dentist using the radiograph to support her discussions, so the patient had some visual imagery to help his understanding.

Although the dentist felt competent to extract the 26, she also considered extirpation of the pulp to relieve Mr G's symptoms, and, as she anticipated a challenging extraction, also discussed the option of a referral to a specialist oral surgeon. However, as Mr G was suffering from acute symptoms, the dentist felt that it was not unreasonable for her to attempt the extraction, and given the circumstances, it was also an appropriate treatment option.

After taking a short time to consider all the information provided, Mr G requested that the dentist proceed with the extraction. He signed a consent form which included information relating to the shape of the disto-buccal root and all the potential risks and complications as discussed with him.

During the attempted extraction, the 26 did fracture and the disto-buccal root remained in situ. A second radiograph confirmed the position and size of the retained root fragment. The dentist did attempt to remove the retained root but was cautious given the high risk of displacing the root into the antrum. Mr G was informed that the extraction was incomplete and that as a piece of the root was retained, it would be necessary to refer him to a specialist colleague.

The dentist provided the necessary aftercare and arranged for a review appointment. During this appointment, Mr G mentioned that he was unhappy about the additional costs that would be incurred in order to complete treatment with the oral surgeon, and asked the dentist to reimburse these additional fees.

The dentist contacted Dental Protection and discussed the case with a dentolegal consultant, who acknowledged the dentist had made comprehensive notes and documented all her discussions with Mr G, including the specific risk of fracture of the disto-buccal root. The records also noted that the patient had declined the option of a referral to a specialist colleague before any treatment had commenced.

Dental Protection advised the dentist that her treatment records clearly reflected that valid consent had been obtained, and whilst the outcome was suboptimal, the dentist had provided appropriate treatment, with a reasonable degree of skill and care, discontinuing the treatment when she felt the removal of the retained root required specialist intervention.

It was agreed that there were strong grounds for the dentist to decline Mr G's request to reimburse the additional treatment costs, and Dental Protection assisted the dentist in providing an explanation of events in a letter to Mr G. In addition, it was suggested that the dentist may wish to consider refunding the fees for the incomplete extraction, purely as a gesture of goodwill to maintain an amicable dentist-patient relationship.

Mr G acknowledged that he had been informed of this possible outcome and that a referral had been offered. He also agreed that the aftercare was to his total satisfaction. He accepted the refund of the treatment fee for the attempted extraction and indicated his appreciation of the gesture of goodwill.

Mr G remained on good terms with the dentist throughout, and later informed her that the retained root had been removed uneventfully by an oral surgeon.

- By providing the patient with all the treatment options and identifying the advantages and disadvantages of each, along with any risks and associated costs – such as the offer of a specialist referral – a dentist can be confident that the choice made by the patient is properly informed.
- Ensuring all discussions with the patient are recorded contemporaneously allows a dentist to rely on their treatment records to defend their position.
- A dentist should always ensure they are working within their clinical competency and be able to recognise when treatment may have progressed beyond their particular expertise or skill set, and provide prompt referral to a specialist colleague when necessary.
- Whilst in this instance the patient accepted the dentist's explanation and appreciated the goodwill gesture, if the patient had chosen to escalate their concerns by pursuing a claim for compensation, Dental Protection would have been in a good position to defend against any attempted litigation because of the dentist's robust treatment records.

# A delayed postoperative healing following an extraction



rs C attended her dentist for an extraction of an unrestorable, fractured 37. The procedure was uneventful and postoperative instructions were provided in the usual way.

She returned a few days later in discomfort and the dentist diagnosed alveolar osteitis. The socket was irrigated and the dentist placed a medicated dressing in the socket. The dentist explained the diagnosis, advised Mrs C to take painkillers and offered to book a review in for the next day.

Mrs C seemed surprised about this and declined the appointment as she had already taken two days off work to attend the clinic for the extraction and the emergency appointment. As there were no signs of infection, antibiotics were not prescribed and she left fairly disgruntled.

Her husband returned to the clinic the next day shouting and being very intimidating in his behaviour. He complained to the receptionist that his wife was still in considerable pain following the extraction of her tooth, and stated that this was down to the poor standard of treatment provided by the dentist. He threatened to report the dentist to the press and the HPCSA and said that he had already posted derogatory comments about the dentist on various social media sites.

The dentist in question was working in another clinic that day, so did not have an opportunity to provide an explanation to Mrs C's husband. He did however contact Dental Protection for urgent advice as he was concerned about the potential impact of any social media criticism. He discussed the case with his dentolegal consultant and explained that although he was unaware of any press coverage to date, there were a handful of comments on social media attempting to undermine his credibility and professional reputation.

The press team at Dental Protection was asked to assist the member and advised that if the dentist was contacted by a newspaper for a comment, he should find out:

- the journalist's name
- the name of the publication
- the aspects of the care and treatment they were seeking comments on
- the deadline for a response
- the journalist's contact details phone number and email address.

The press team also provided the following helpful advice:

- Do not respond to any questions immediately – instead take some time to consider a response or to seek advice.
- Maintain your professionalism at all times and do not be tempted to discuss a patient's treatment in a public domain.
   If you cannot discuss the patient's treatment for confidentiality reasons then you should say so.
- Avoid saying 'no comment' as it sounds defensive. Ensure you come across as co-operative and inform the reporter that you will come back to them.
- Contact the Dental Protection press office for advice and liaise with your employer/practice where appropriate.

The dentist was reassured that the press team could liaise with journalists if necessary and provide a statement on his behalf.

Steps were also taken to address the negative comments made on social media; the administrator of the social media page was contacted and the unfair and inappropriate comments were asked to be removed.

Dental Protection recognises that patients increasingly use social media channels to highlight concerns about their treatment and care where previously this would have been privately communicated to the practice. We would encourage members to respond to both positive and negative online feedback. Responding to online comments demonstrates you are listening and care about feedback; however, you should always express a willingness to address any concerns offline where confidentiality can be respected.

The situation was amicably resolved by arranging for another dentist to review Mrs C. This dentist confirmed the diagnosis and explained to the patient that dry socket was a recognised complication and that the pain would subside within a few days and the socket would heal.

It is always advisable to request Dental Protection's assistance from the outset when faced with unexpected clinical outcomes and/or complications that may lead to a patient complaint. In this situation, the dentist was able to identify a strategy to manage the adverse social media coverage and potential harm to his reputation by contacting Dental Protection immediately.

- The dentist failed to warn the patient about the possibility of alveolar osteitis at the outset. Consequently, when the patient developed a recognised postoperative complication she became alarmed and blamed the dentist.
- An opportunity was also missed when the dentist realised that the patient left the clinic unhappy. It may have been worthwhile considering contacting the patient later on that evening to enquire how she was and provide further support and advice.

## Leaving a sour taste in the mouth



ssociate dentists leave their current practice for a variety of reasons, and occasionally this can be due to a breakdown in communication and issues surrounding working relationships within the practice. When an associate leaves a practice on bad terms this can be the catalyst for unexpected and occasionally unsubstantiated patient complaints. This scenario can be distressing and difficult to manage if there is no agreement with the practice owner in relation to how to manage post-treatment issues that would otherwise be addressed by the dentist had they remained at the practice.

It is common practice for an agreed sum of money to be withheld by the principal for an agreed period of time when an associate leaves a practice, to allow minor problems to be resolved.

### **CASE STUDY**

The relationship between a principal and an associate had deteriorated to such an extent that the associate had left the practice.

The associate was clinically very competent and experienced, and had completed a number of challenging 'tooth wear' cases. One particular patient, Mr L, had been treated with composite build up restorations on numerous teeth to conservatively manage his tooth wear and the finished result was satisfactory. Whilst the associate's clinical records reflected the merits and limitations of composite resin versus porcelain restorations, there was no mention that further charges would apply for the maintenance and/or repair of these restorations. When Mr L required some fairly minimal general polishing of the composite restorations due to surface staining, he said he had not been informed that additional

charges would apply and did not expect the owner of the practice to charge him for this treatment.

Mr L resented being asked to pay for polishing the composites and raised the issue with the principal, who passed the complaint to his former associate. Although the associate had moved over 70 miles away, he offered to review the patient and provide the necessary treatment at no cost, but the patient was understandably unwilling to travel to see him.

This scenario was not an isolated example; it was a recurring story involving a number of patients who required similar maintenance work. Rather than completing this work as a gesture of goodwill to maintain the reputation of the practice, the principal encouraged every minor concern to develop into a complaint that required a formal response from the associate. The fact that the patients were being charged an overinflated cost for maintenance treatment by the principal only added to their dissatisfaction.

The associate contacted Dental Protection, and with the benefit of hindsight, realised that he had not made it clear to Mr L - or to the other patients - that ongoing maintenance would be chargeable. He recognised that there had been no clarity regarding what aspects of the treatment were covered by the original fee, and as a result, patients had unilaterally made some assumptions.

Dental Protection advised the associate to talk to the principal and to try and come to an agreement so as to avoid further incidents that could be harmful to both their reputations.

The associate and principal reached an agreement between them to cover the reasonable cost of post-treatment maintenance/polish appointments.

- This case study illustrates the importance of maintaining professional relationships and taking the time to agree how patient care can, and should, be handed over when a dentist leaves a practice.
- There should be a signed agreement that includes a clause regarding the retention of fees for remedial work when an associate leaves a practice. This avoids disputes and disagreements that may arise after the departure of an associate.
- When planning treatment that requires ongoing maintenance, clear explanations should be given to the patient and documented in the record. This should include an explicit statement as to what the initial fee includes and what charges may apply in the future. This should be set out clearly in writing for the patient and a copy retained in the records, so everyone knows what to expect.
- Financial disputes between the principal and an associate should be resolved between the two parties and not involve the patient.

# Protecting your reputation

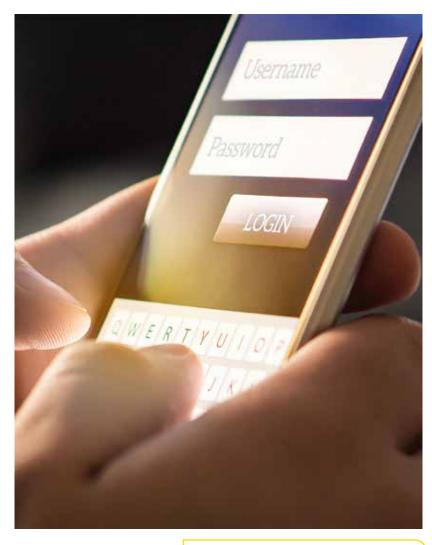



dentist provided functional orthodontic treatment for a tenyear-old patient.

The treatment did not get off to a good start due to the patient failing to fully comply with advice and instructions on the requirement to wear the appliance.

The child's mother wished to discontinue treatment so she could seek care elsewhere for her child, in the hope they would have better success. The dentist thought he had resolved the situation amicably by providing a copy of the records to facilitate ongoing care and a full refund of fees.

66 77

As well as the defamatory comments published on Google, the patient's mother also sent a number of threatening emails to the dentist.

The patient attended another practitioner and it became apparent that the patient's mother had posted a Google review about the first dentist, alleging he was a terrible dentist; that he caused harm to her and her son; and that his motivation was financial.

As well as the defamatory comments published on Google, the patient's mother also sent a number of threatening emails to the dentist.

The dentist worked in a small, close-knit community, and news of these harmful, negative reviews spread quickly and started to have an impact on the popularity of the practice.

Shortly after the dentist contacted Dental Protection, an attorney was instructed to assist. They prepared a strongly worded letter to the mother to 'cease and desist' her actions, consequent to which the reviews were removed and the persistent, threatening emails ceased.

- Dental Protection is here to support you, and because we have the legal resources on hand to support members when it matters most, we can act quickly to advise and protect your professional reputation.
- Practices should remain vigilant and monitor any comments on websites and social media platforms and seek advice if they have the potential to damage the professional reputation of the practice.
- If you receive a request for clinical records, be aware of any latent and underlying concerns and try and resolve these within the practice. This is an example of risk containment.
- Whilst a refund of fees can be enough to prevent the escalation of a complaint, be aware that patients can seek redress in other ways, such as highlighting their unaddressed concerns on feedback platforms used by practice websites and other social media channels.

©TAndreyPopov@gettyimages.co.ulk

Case Study

## Short term orthodontics

iss N attended an examination appointment with a new dentist, unhappy with the appearance of her upper teeth. She informed the dentist that she'd had an assessment with an orthodontist a few years ago and was told fixed appliances were necessary. Miss N wanted a 'quick result' as she was getting married in six months and was aware the dentist provided a clear aligner treatment system. The dentist carried out some checks using the clear aligner system programme and informed her about the costs of the treatment, indicating a good result was possible within six months. Miss N was happy to proceed on this basis.

Treatment continued for four months, with Miss N becoming increasingly frustrated at each review by the lack of progress. The dentist queried whether she was wearing the aligners for the prescribed periods of time. Miss N reassured the dentist she was indeed wearing the aligners for the correct periods of time and was anxious to have the treatment finished due to her wedding drawing near. The dentist continued to reassure her and consulted with the clear aligner programme mentor who advised that additional aligners were now necessary.

The dentist relayed this to Miss N at the following review. Although she was extremely disappointed, she still wanted to continue treatment and accepted this would not be finished by the time of her wedding.

A further five months passed and it became apparent that the case was not progressing how Miss N had expected. She also began to experience occlusal problems and had developed an anterior open bite. The dentist

accepted that progress had been slow and offered to refer her to an orthodontist.

The orthodontist advised that due to Miss N's crowding and the skeletal profile, tooth extraction and fixed appliances were necessary in order to correct the treatment. The patient was extremely upset and complained in writing. She alleged that the dentist had misled and misinformed her at the time of the initial examination about the duration of the treatment to achieve the desired result. She requested the dentist refund the treatment fees and cover further costs to continue her care with the specialist orthodontist. Miss N indicated that she was prepared to escalate her complaint to the HPCSA or consider a claim for clinical negligence if she did not receive what she believed to be a fair and satisfactory

The dentist contacted Dental Protection for advice. A close scrutiny of the patient's clinical records indicated that these were insufficient and incomplete and therefore it could not be shown that an appropriate examination and subsequent diagnosis had been made, or that a suitable treatment plan had been formulated. As a result, the dentist would be vulnerable in the event of an escalation and further inquiry. The records suggested that treatment options - such as fixed appliances and/or referral to a specialist orthodontist - had not been discussed, which amounted to a failure in obtaining valid consent. A specialist orthodontic report concluded that due to Miss N's severe crowding, she would always have needed fixed orthodontic treatment to achieve a satisfactory outcome.

Although the treatment was initially an elective procedure, Miss N's occlusion was now unstable and further treatment was necessary. Dental Protection discussed with the member whether he would be prepared to refund the treatment costs in view of the patient's dissatisfaction, and he agreed.

With Dental Protection's advice and assistance a letter was sent to Miss N. It included an apology and the case was resolved by a refund of treatment fees and a contribution towards the additional cost of further treatment with the specialist orthodontic consultant.

- Ensure all treatment options and any appropriate referrals – are offered to the patient, along with the advantages and disadvantages of each, in order to demonstrate a valid consent has been achieved.
- Be aware of your professional limitations and work within the limits of your competence.
- Assess each case carefully to avoid attempting treatment beyond your clinical capabilities, even if the patient demands it.
- Do not agree to unrealistic or impracticable treatment times.

### **CONTACTS**

You can contact Dental Protection for assistance dentalprotection.org

Membership services

Telephone +27 11 484 5288 member.help@dentalprotection.org

Dentolegal advice

Telephone +27 11 484 5288 enquiries@dentalprotection.org

Dental Protection Limited is registered in England (No. 2374160) and is a wholly owned subsidiary of The Medical Protection Society Limited ("MPS") which is registered in England (No. 36142). Both companies use 'Dental Protection' as a trading name and have their registered office at Level 19, The Shard, 32 London Bridge Street, London, SE1 9SG.

Dental Protection Limited serves and supports the dental members of MPS with access to the full range of benefits of membership, which are all discretionary, and set out in MPS's Memorandum and Articles of Association. MPS is not an insurance company. Dental Protection® is a registered trademark of MPS.